

Dyshormia in focal epilepsy

Disormia em Epilepsia Focal

Mauricio F. Villamar¹, Frank G. Gilliam¹

A 37-year-old man was evaluated for recurrent episodes of impaired awareness since childhood. EEG showed right temporal focal dysormia (Figure 1). MRI revealed a right temporal mass (Figure 2).

Niedermeyer coined the term “dyshormia” to define epileptiform discharges that occur in conjunction with K-complexes on arousal from sleep¹. Although dyshormia

was originally described in generalized epilepsies¹, unilateral, focal dyshormia is occasionally seen in focal epilepsies².

In focal epilepsies, epileptiform discharges associated with K-complexes are typically ipsilateral to the epileptogenic zone, and are more common in frontal than in temporal lobe epilepsies². Their presence can assist in localization of epileptogenic regions.

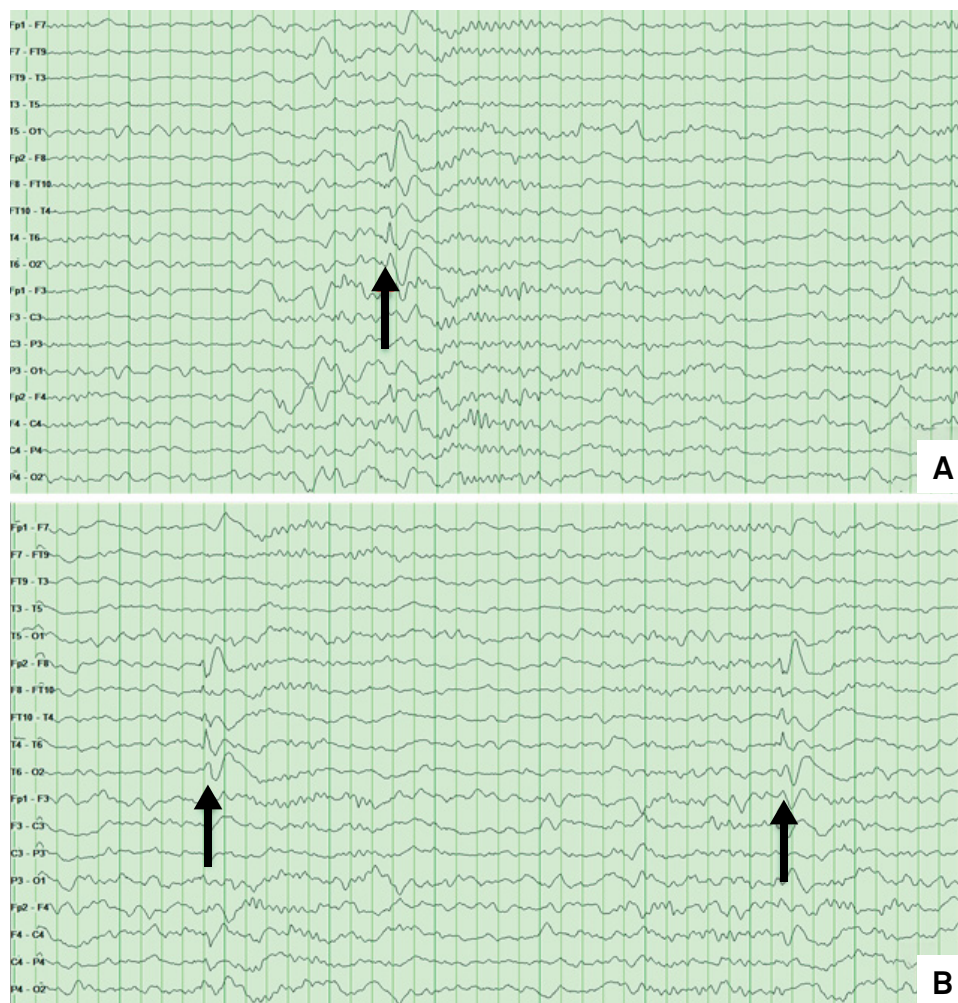

Figure 1. Electroencephalographic abnormalities in focal dysormia. A) and B) Right temporal epileptiform K-complexes during N2 sleep (arrows).

¹University of Kentucky Department of Neurology, Lexington, KY, USA.

Correspondence: Frank G. Gilliam; Department of Neurology, University of Kentucky; 740 S Limestone St.; Kentucky Clinic – J417; Lexington, KY, USA 40536-0298; E-mail: f.gilliam@uky.edu

Conflict of interest: There is no conflict of interest to declare.

Received 22 February 2018; Accepted 25 March 2018.

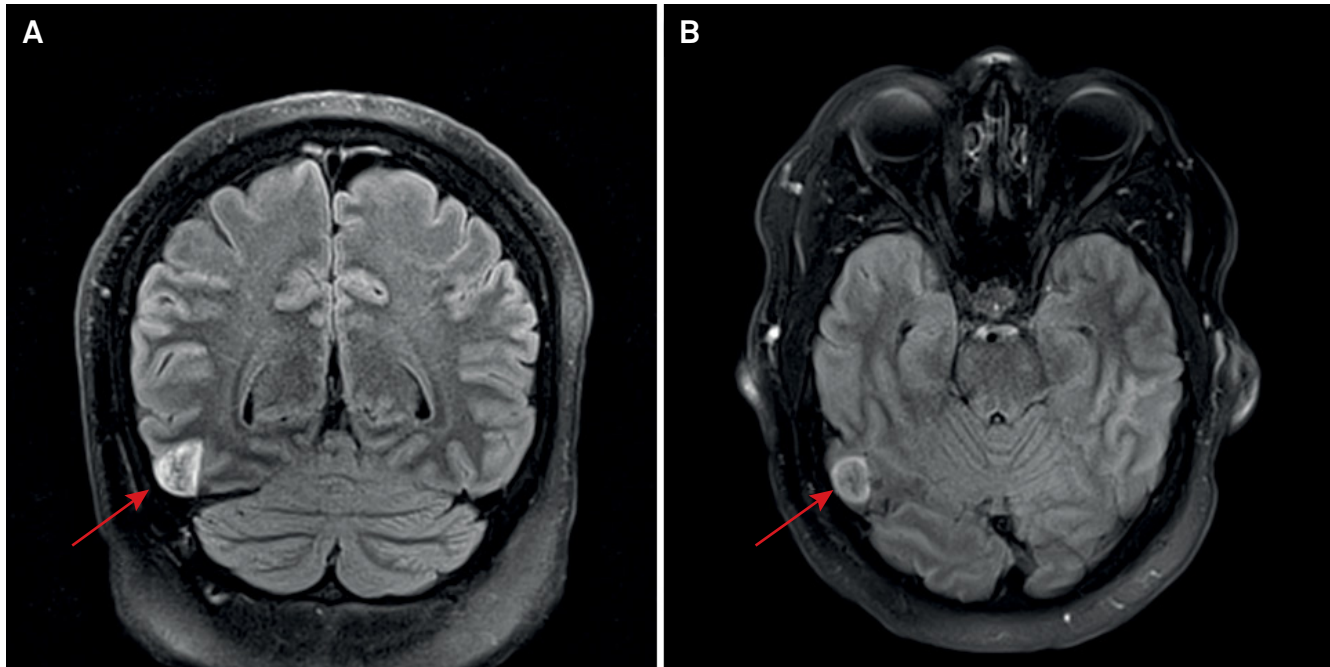

Figure 2. Neuroimaging showing a right temporal mass. A) coronal and B) axial non-contrast T2-FLAIR-weighted brain MRI shows a hyperintense right posterior temporal lobe lesion with heterogeneous internal signal (arrows). Pathology revealed a dysembryoplastic neuroepithelial tumor, WHO grade I.

References

1. Niedermeyer E. Epileptiform K complexes. *Am J Electroencephalogr Technol.* 2008 Mar;48(1):48-51.
2. Geyer JD, Carney PR, Gilliam F. Focal epileptiform spikes in conjunction with K-complexes. *J Clin Neurophysiol.* 2006 Oct;23(5):436-9. <https://doi.org/10.1097/01.wnp.0000228499.92313.d6>